

Research Journal of Pharmaceutical, Biological and Chemical Sciences

Antiarthritic Activity of *Murraya exotica* Linn Against Formaldehyde Induced Arthritis In Wistar Rats.

MNL Aishwarya¹, P Mounika¹, J Mounika¹, M Shankar^{1*}, G Mallikarjuna², and M Niranjan Babu³, and N Nagaraju⁴.

¹Department of Pharmaceutical Chemistry, Seven Hills College of Pharmacy, Tirupati, A.P-517561, India ²Department of Pharmacology, Seven Hills College of Pharmacy, Tirupati, A.P-517561, India. ³Department of Pharmacognosy, Seven Hills College of Pharmacy, Tirupati, A.P-517561, India. ⁴Department of Microbiology, Sri Venkateswara Arts College (UG & PG), Tirupati, A. P-517561, India

ABSTRACT

The study was aimed to evaluate anti-arthritic activity of hydro-alcoholic extract of leaves of *Murraya exotica* Linn against formaldehyde induced arthritis in wistar rats. Arthritis was induced using 0.1ml (2% v/v) of formaldehyde administered into plantar region of the left hind paw on day 1 & 3. Concurrent administrations of Aceclofenac (50 mg/kg, i.p.)and hydro-alcoholic leaf extract of *M.exotica* (200 & 400 mg/kg, b.wt.,p.o)for 10 days served as standard & test control. Arthritic activity was evaluated by measuring the changes in paw diameter during study and also at the end of the study, alterations in hematological and biochemical parameters were estimated supported by radiographical examination of joints & histopathology of liver were compared to arthritic control. The results demonstrated significant anti-arthritic activity of *M.exotica* at both doses (200 & 400 mg/kg, b.wt., p.o) by ameliorating the changes in physical, hematological & biochemical parameters as compared to arthritic control evidenced by the radiographical examinations and histopathology of liver.

Keywords: Anti-arthritic activity, Murraya exotica Linn, Aceclofenac, Radiographical examination.



*Corresponding author



INTRODUCTION

Traditional medicinal plants were used for the treatment of various diseases from many centuries where gained their importance in traditional knowledge periodically[1]. India is known as the Emporium of Medicinal plants due to availability of several thousands of medicinal plants in the different bioclimatic zones. Anti-inflammatory diseases including rheumatoid arthritis are still one of the main health problems of the world's population. Plant drugs are known to play a vital role in management of inflammatory diseases [2]. The phytoconstituents from plant origin are potential against arthritis. The use of natural remedies for the treatment of inflammatory and painful conditions has a long history, starting with Ayurvedic treatment and extending to the European and other systems of traditional medicines.

Rheumatoid arthritis (RA) is a chronic, systematic, autoimmune, progressive, inflammatory disorder which affecting the synovial joints and produced the inflammation in the synovial membrane; that leads to joint destruction, disability and restricted joint movements. The most common effect of the RA is pain, inflammation and tissue damage [3]. Pro-inflammatory cytokines such as tumor necrosis factor- α (TNF- α), interleukin (IL)-1 β and IL-6 are important mediators of the disease perpetuation. The arthritis usually begins in the small joints of the hands and the feet, spreading later to the larger joints, the inflamed joint lining or synovial extends and then erodes the articular cartilage and bone, causing joint deformity and progressive physical disability. Extra-articular features include nodules, pericarditis, pulmonary fibrosis, peripheral neuropathy and amyloidosis [4].

The prevalence of rheumatoid arthritis varies between 0.3% and 1% worldwide and is more in developed countries mainly affecting women than men (3:1). Generally, it strikes between 30 and 55 years affecting 0.5-1.0% of adults with 5-50 per 1,00,000 new cases annually [5]. There is no known cure for RA but several drugs such as anti-inflammatory and disease modifying anti-rheumatoid drugs are used in mono or combination therapies to inhibit the disease process. However, prolonged use of these drugs is associated with deleterious side effects such as gastric ulceration, hemorrhage, anemia, and kidney dysfunction [6]. Thus, in recent times, researchers have been directed towards the use of biologics and plant-derived drugs providing an effective cure for the treatment of RA and to overcome the serious drawbacks.

Murraya exotica Linn.Mantiss., synonym *Murraya paniculata* Linn Jack locally known as Kamini; *Murraya* is one of the 150 genera from the family Rutaceae. Among the 14 global species belonging to this genus, *Murraya koenigii* and *Murraya exotica* have been found in India [7].Traditionally the plant possesses stimulant, astringent, abortive properties and is used to treat diarrhea, dysentery, cuts, body aches and venereal diseases. Infusion of the leaves and flowers is tonic and stomachic. It is said to be aromatic, refrigerant, digestive and beneficial in coughs, giddiness, hysteria, thirst and burning of the skin [8]. Phytochemical screening of leaf extract reveals the presence of alkaloids (tamynine) [9], Coumarins (paniculatine, coumurrayin) [9,10]. A complex mixture of 70 Polymethoxylated Flavonoids (PMFs) have been reported from leaves of the plant, which included 45 flavones, 17 flavanones and 8 PMFs glycosides [11].Various pharmacological uses reported for *Murraya exotica* Linn such as Anti-diabetic, Anti-oxidant, Anti trypanocidal, Antimalarial, Antibacterial, Antifungal [12,13], Antinociceptive, Stimulant & Astringent[14], Antiinflammatory, Antiviral [15,16], Anti-diarrhoeal, Oxytocic, Anti-Fertility [17] the essential oils was reported to possess anti-amebic activity [18], Anticoagulant [19], Antimycobacterial, Antitumor [14,20,21,], Antibiotic activity against *Micrococcus pyogenes*, Var. aureus and E.coli [22].



Figure 1: Murraya exotica plant







Figure 2: M.exotica leaves after collection

Taking these facts into considerations, the present study was aimed at evaluating the antiarthritic activity of the hydro-alcoholic extract of leaves of *Murraya exotica* Linn against formaldehyde induced arthritic rats.

MATERIALS AND METHODS

Collection, identification& authentication of plant material

The leaves of *Murraya exotica* were collected from seshachalam hills, Tirupati, Andhra Pradesh. The samples of the plant were identified and authenticated (voucher No.: NN253) by Dr. N. Nagaraju, Asst. Professor in Botany & Head, Dept. of Microbiology, Sri Venkateswara Arts College (UG & PG), Tirupati, Andhra Pradesh.

Preparation of plant extract

The collected leaves were separated from undesirable materials. They were dried in open air for 4 weeks as shown in figure 3. The shade dried leaves were ground into a coarse powder with the help of a pulverizer. The powdered drug was subjected to percolation with 70% ethanol using soxhlet apparatus in 1:4 ratio. The extraction was carried out until the solvent becomes colorless. The extract was evaporated on a hot plate at 40°C. The marc of crude drug obtained was set for complete drying in a dessicator using calcium chloride until dried powder of the crude drug was obtained. The powdered form of crude drug was suspended in 1% CMC (Micro Crystalline Cellulose), to produce a concentration of 200mg and 400 mg/kg, b.wt.as low dose & high dose.



Figure 3: *M.exotica* leaves set for shade drying



9(3)

Figure 4: Marc of crude drug set for drying in Desicator

Animal husbandry

Healthy, Adult, Male, Wistar rats weighing 130-150gms were acclimatized under standardized conditions with 12-hour light/dark cycle, 24°C and 35 to 60% humidity, provided free access to pellet diet and purified drinking water *adlibtium* [23]. The experimental protocol was approved by Institutional Animal Ethical Committee (Approval no. 1995/PO/Re/S/17/CPCSEA).

May-June

2018

RJPBCS



Induction of arthritis

Arthritis was induced using 0.1 ml (2% v/v) of formaldehyde solution administered at planter surface of the left hind paw on day 1 & day 3 of experimental period [2, 24]. The animals were divided into five groups each consisting of six animals.

Experimental Protocol:

- **Group 1** Animals received 0.5 mL normal saline per oral (p.o)
- **Group 2** Animals received 0.1 ml 2% (v/v) of formaldehyde solution administered at planter surface of the left hind paw [2, 24] on day 1 & 3.
- **Group 3** Animals received Aceclofenac sodium 50 mg/kg, b.wt., i.p for 10 days in animals pretreated with formaldehyde.
- **Group 4** Animals received HAME 200 mg/kg, b.wt., p.o for 10 days in animals pretreated with formaldehyde.
- **Group 5** Animals received HAME 400 mg/kg, b.wt., p.o for 10 days in animals pretreated with formaldehyde.

Assessment of Anti-arthritic activity

The rat paw diameter was measured by using digital vernier calipers [2, 24] on day 1, 2, 4, 6, 8, 10 of experimental period. On 10th day, animals were sacrificed& blood was collected by cardiac puncture for estimation of hematological such as RBC, WBC & Hb [25] and serum biochemical parameter such as SGOT, SGPT, ALP, TP, ALB [26] by using various diagnostic kits. Radiological examination was done for the knee joints on day 10 after the last dose administration of test extract and standard drug. Histopathology of liver tissue was done on day 10 of experimental period.



Figure 5: Digital Vernier Caliper Figure 6 & 7: Recording of Paw diameter using digital vernier calipers

RESULTS

Table 1: Results of phytochemical screening of HAME

Test for phytochemical group	Reagent	Results of HAME	
Carbohydrates	Fehling's Test	+	
Alkaloids	Dragendroff's Test	+	
Tannin	Ferric chloride test	+	
Saponin	Frothing Test	+	
Amino Acids	Ninhydrin Test	-	
Glycosides	Legal's Test	+	
Cardiac Glycosides	Raymonds Test	-	
Flavonoids	Shinoda test	+	

+: Positive result; -: Negative result

May-June

2018

RJPBCS

Page No. 208



Table 2 showed a significant increase in paw diameter in formaldehyde induced arthritic group until day 6 with further constant paw diameter. The treatment with HAME (200 & 400 mg/kg, b.wt.) and standard (Aceclofenac 50mg/kg, b.wt.) showed reductionin paw diameter compares to arthritic control which was depicted in graph 1.

Table 2: Effect of HAME on paw diameter in formaldehyde induced arthritic rat

Groups	PAW DIAMETER (mm)					
	Day 1	Day 2	Day 4	Day 6	Day 8	Day 10
Arthritic [0.1ml of 2% v/v formaldehyde in normal saline]	4.252±0.1487	4.700±0.111	5.263±0.119	5.798±0.117	6.335±0.113	6.853±0.103
Standard [Aceclofenac -50 mg/kg, b.wt.]	4.140±0.054***	4.522±0.048***	5.353±0.0449***	6.077±0.0243***	5.560±0.0273***	5.025±0.027***
HAME – I [200 mg/kg, b.wt]	4.388±0.059***	4.802±0.034***	5.887±0.0149***	6.588±0.0175***	5.885±0.0227***	5.012±0.0317***
HAME – II [400 mg/kg, b.wt.]	4.937±0.045***	5.410±0.0375 ^{***}	5.963±0.248***	6.777±0.0176 ^{***}	6.220±0.0203***	5.413±0.0168 ^{***}

Values are expressed as mean ± SEM (n=6). *P<0.05,**P<0.01,***P<0.001. as compared with arthritic control

(One-way ANOVA followed by Dunnett's test).

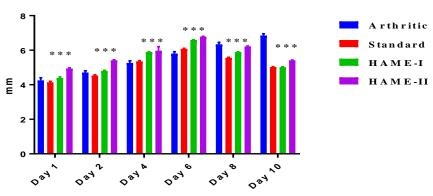

Graph 1: Effect of HAME on Paw diameter in Formaldehyde induced arthritic rats



Table 3 showed an increase in WBC and decrease in the RBC &Hb levels in formaldehyde induced arthritic rats compared to vehicle control. The levels of RBC, WBC &Hb were ameliorated upon administration with test extracts at both dose levels (200 & 400 mg/kg, b.wt.) & standard dose (50 mg/kg, b.wt) shown in graphs 2 & 3.

Groups	WBC	RBC	Haemoglobin
	(Cells / mm ³)	(millions of cells /	(gm %)
		mm³)	
Vehicle	7374±173.1	5.987±0.091	14.76±0.220
[0.5 mL of Normal saline]			
Arthritic	13465±487.4	4.020±0.229	9.35±0.294
[0.1ml of 2% v/v formaldehyde in			
normal saline]			
Standard	8027±151.4***	5.490±0.273***	12.75±0.301***
[Aceclofenac-50 mg/kg, b.wt.]			
HAME – I	12277±312.5*	4.822±0.167*	10.71±0.153***
[200 mg/kg, b.wt]			
HAME – II	9157±294.9***	5.473±0.1926***	12.07±0.251***
[400 mg/kg, b.wt.]			

Table 3: Effect of HAME on hematological parameters in formaldehyde induced arthritic rats

Values are expressed as mean ± SEM (n=6). *P<0.05, **P<0.01, ***P<0.001. as compared with arthritic control (One-way ANOVA followed by Dunnett's test).

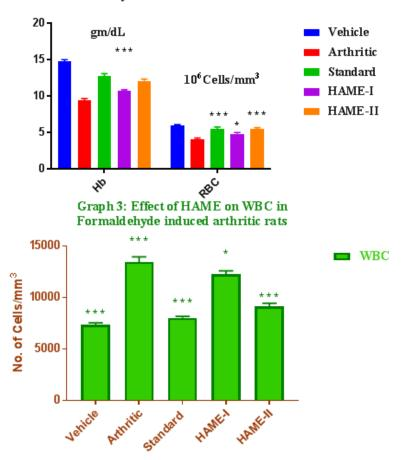

Graph 2: Effect of HAME on Hb & RBC in Formaldehyde induced arthritic rats

Table 4 showed a significant increase in SGOT, SGPT, ALP and decrease in the TP, ALB levels in formaldehyde induced arthritic rats compared to normal vehicle control. The abnormal serum biomarkers levels were

May-June

2018

RJPBCS



restored upon administration with test extracts at both dose levels (200 & 400 mg/kg, b.wt) & standard dose (50 mg/kg, b.wt) shown in graph 4 & 5.

Groups	SGOT	SGPT	ALP	ТР	ALB
Groups					
	(IU/L)	(IU/L)	(IU/L)	(g/dL)	(g/dL)
Vehicle	45.62±1.216	42.98±1.162	150.10±1.538	6.128±0.1385	5.047±0.129
[0.5 mL of Normal					
saline]					
Arthritic	120.5±1.337	87.10±2.453	255.0±5.006	3.532±0.246	2.560±0.205
[0.1ml of 2% v/v					
formaldehyde in					
normal saline]					
Standard	48.95±1.416 ^{***}	55.52±2.652***	171.50±2.426***	5.603±0.276***	4.915±0.252***
[Aceclofenac -50					
mg/kg, b.wt.]					
HAME – I	96.43±1.311***	76.86±1.423***	217.90±3.992***	4.688±0.152**	3.392±0.118 [*]
[200 mg/kg, b.wt]					
HAME – II	76.22±1.331 ^{***}	62.10±1.564 ^{***}	181.90±3.716 ^{***}	4.995±0.237 ^{***}	4.153±0.256 ^{***}
[400 mg/kg,					
b.wt.]					

Table 4: Effect of HAME on biochemical parameters in Formaldehyde induced arthritic rats

Values are expressed as mean ± SEM (n=6). *P<0.05,**P<0.01,***P<0.001. as compared with arthriticcontrol (One-way ANOVA followed by Dunnett's test).

Graph 4: Effect of HAME on Biochemical parameters in Formaldehyde induced arthritic rats

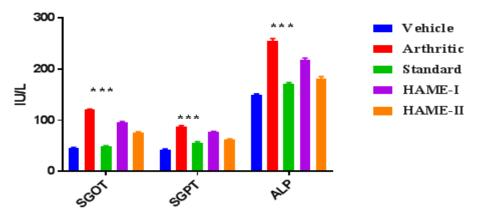

Graph 5: Effect of HAME on Total protein & Albumin parameters in Formaldehyde induced arthritic rats

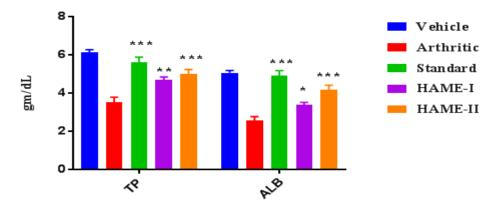



Radiographic Analysis:

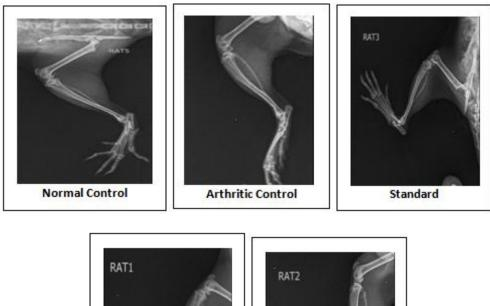

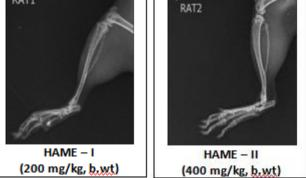

Figure 8: Radiographical examinations

HISTOPATHOLOGY OF LIVER:

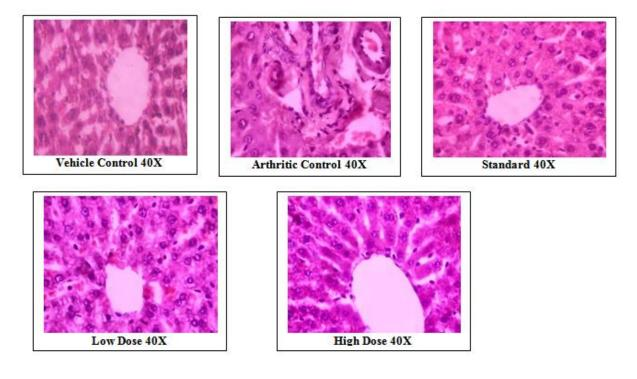



DISCUSSION

Rheumatism was one of the oldest diseases of mankind affecting large population in the world[23]. It is a complicated refractory autoimmune disease characterized by a number of inflammatory and destructive events such as joint pain and swelling, synovial hyperplasia, pannus formation, cartilage and bone erosions, joint malformation etc.,[27]. The RA due to the presence of pro-inflammatory markers, cytokines and leukotrines. The primary inflammatory markers are IL-1, TNF- α , IL-6, IL-15, IL-16, IL-17, IL-18, IFN- γ and granulocyte macrophage colony stimulating factor, chemokines such as IL-8, macrophage inflammatory protein-1 and monocyte chemo attractant protein-1. TNF- α blockade, IL-1 blockade, B cells therapy, IL-6 blockade and Angiogenesis blockade, these are therapeutic target for its treatment[5].

In RA, destructive molecules produced by an abnormal immune system response which is responsible for continuous inflammation of the synovium. Collagen is gradually destroyed, narrowing the joint space and finally damaging bone. In a progressive RA, destruction of the cartilage accelerates. Further pannus (thickened synovial tissue) formation occurs due to the accumulation of fluid and immune system cells in the synovium. The pannus produces more enzymes which destroy nearby cartilage, worsening the area and attracting more inflammatory white cells. There are two most important components of immune system i.e. B cells and T cells lymphocytes that play important role in inflammation associated with RA. If the T cell recognizes an antigen as "non-self," it will produce chemicals (cytokines) which cause B cells to multiply and release antibodies circulate largely in the bloodstream, recognizing the foreign particles and triggering inflammation in order to rid the body of the invasion[28]. There are various steps involved in inflammatory responses in RAdisease[29].

In current study, the anti-arthritic activity of HAME has been carried out using formaldehyde induced arthritic rat model. Here the plant leaves were powdered and subjected to percolation with 70% ethanol using soxhlet apparatus in 1:4 volumes. The extraction was carried out until the colourless solvent appears in the siphon tube. The solvents were removed from the extract by subjecting to the temperature of 40° C using heating mantle. The dried extract thus obtained was kept in desiccator until for further use. The extract was suspended using 1% CMC powder in distilled water[2]. The extraction yield was found to be 23%.

The phytochemical analysis of HAME revealed the presence of alkaloids, Flavonoids, carbohydrates, tannins, glycosides and saponins. Flavonoids and Tannins possess different mechanisms in various pharmacological activities[30]. Based on the previous data of acute toxicity studies conducted as per OECD - 423, high dose and low doses were selected as 10% and 20% of administered maximum dose of 2000 mg/kg, b.wt.[31]. The choice of the animal strain has been found to be very important for the performance of this test. Wistar albino rats have been proven to be very suitable in contrast to other substrains. This was mainly due to the structural homology of rat TNF and similarity in CYP 450 enzyme system [32].

The formaldehyde-induced model of arthritis is useful to assess the potential anti-arthritic and antiinflammatory effects of a substance, partially resembling the characteristics of human arthritis [33-36].Screening of anti-arthritic activity using formaldehyde induced arthritis in rats is considered as a modern, scientific, internationally approved standard experimental procedure [37].

In the current study, RA was induced using 0.1ml of 2% v/v formaldehyde in normal saline into the planter surface of the left hind paw, on the first and third day of the experimental period [38]. Formaldehyde injection causes a chronic inflammation of the rat foot, which involves the proliferation phase of inflammation elicited by COX mediators [33-36]. Swelling around the ankle joint and paw of arthritic rat is considered to be due to the oedema of particular tissue such as ligament and capsule[39]. Formaldehyde injection elicits localized inflammation and pain in the early phase followed subsequently by a phase of tissue mediated response [40]. This late phase produces proliferative joint inflammation leading to articular changes similar to those seen in RA [36]. The development of oedema in the paw of the rat after injection of formaldehyde is due to the release of histamine, serotonin and the prostaglandin like substances at the site of injection. Prostaglandins are generated in primary inflammatory phase and auto antibodies are generated in secondary immunological state. Release of various inflammatory mediators including cytokines (IL-1B and TNF- α), interferon and PDGF are responsible for the initiation of pain along with swelling of the limbs and joints, bone deformations and disability of joint function[41].

May-June

2018

RJPBCS

9(3)

Page No. 213



Aceclofenac (AC) is an effective non-steroidal anti-inflammatory drug, which possess remarkable antiinflammatory, analgesic and anti-pyretic properties. The analgesic and anti-inflammatory efficacy of AC is generally equivalent to that of comparator non-steroidal anti-inflammatory drugs with similar onset of action [42]. It is also used for the treatment of Rheumatoid arthritis and Osteoarthritis, which reduces levels of prostaglandin E_2 in the synovial fluid and suppresses its production by blood polymorphonuclear leukocytes or mononuclear cells. The oral administration of AC causes GI ulcers and bleeding with chronic use [43]. AC is available as oral, rectal and injectable formulation [44].

The injection of formaldehyde significantly increased the diameters of rat paw and ankle as compared to the vehicle control due to the soft tissue swelling around the ankle joints appeared during the progress of arthritis, which was considered as oedema of the exacting tissues[45]. Treatment with standard (aceclofenac 50 mg/kg, b.wt.) and test extract at both dose levels (200 & 400 mg/kg, b.wt.) reduced the paw edema when compared to the arthritic control group,this may be due to inhibition of the release of inflammatory mediators owing to its anti-inflammatory activity.

In the current study, the rats with formaldehyde induction exhibited a reduction in RBC and Hb level causing anaemia as a common diagnostic feature with chronic arthritis [46]. The treatment with HAME-II (400mg/kg, b.wt.) exhibited a significant increase in RBC count and with HAME-I (200mg/kg, b.wt.) exhibited a less significant increase in RBC count when compared to that of arthritic model and causes recovery from the anaemic condition compared to arthritic control.

Increase in WBC count is the indications for the infectious and inflammatory diseases attributed to systemic response of the rats to paw inflammation induced by formaldehyde [47]. The significant increase in Total WBCs count in arthritic control group may be due to the stimulation of immune system against the invading antigens [48]. The migration of leukocytes is more significantly suppressed in Standard control & HAME-II (400 mg/kg, b.wt.) and less significantly suppressed in HAME-I (200 mg/kg, b.wt.).

Elevated level of serum SGPT and SGOT in formaldehyde induced arthritic rats can be due to increase in the liver and bone fraction, implicating a localized bone loss in the form of bone erosion, as the enzyme is released into the circulation in the course of bone formation and resorption [49,50]. Cytoplasmic cellular enzymes, such as alkaline phosphatase (ALP) membrane bound indicator of type 2 cell secretory activity or the lysosomal enzyme β - glucuronidase, an indicator of phagocytic activity, can also be used as sensitive markers of cellular integrity and cellular toxicity induced by pathological conditions [51]. Increase in ALP level in formaldehyde induced arthritic rats was due to disease causing bone remodelling causing its elevation [52, 53]. The treatment with the HAME-I & II (200 mg/kg, b.wt., 400 mg/kg, b.wt.) significantly reduced the elevated levels of SGOT, SGPT & ALP when compared to the arthritic control.

Formaldehyde induces arthritis by denaturing proteins at the site of administration, which produces immunological reaction against the degraded product [54] resulting in decrease of serum total protein. The reduced protein levels were reverted back upon treatment with test extracts (200 & 400 mg/kg, b.wt.) when compared to the arthritic control.

Previous studies have reported that protein denaturation is one of the leading causes of inflammatory as well as arthritic diseases, which causes production of auto antigens, progressing to certain rheumatic diseases [55]. The main mechanism involved in protein denaturation is characterized by changes or alterations in hydrophobic, electrostatic, hydrogen and disulphide bonding among the protein molecules [56]. The treatment with the HAME-II (400 mg/kg, b.wt.) has shown more and HAME-I (200 mg/kg) has shown less significant increase in albumin levels when compared to the arthritic control.

Radiographic changes in RA condition is useful diagnostic measures which indicate the severity of the disease. Soft tissue swelling is the earlier radiographic sign, whereas prominent radiographic changes like bony erosions and narrowing of joint spaces can be observed only in the developed stages (final stages) of arthritis [57]. In formaldehyde induced rat (group II), soft tissue swelling along with narrowing of the joint spaces were observed which implies the bony destruction in arthritic condition. The Aceclofenac treated groups augments the biosynthesis of extracellular matrix imparting chondroprotective effect in RA[58,59]. Extract treated groups also shows significant recovery form bony erosion and regain of normal architecture of joint occurs.

May-June



Induction of formaldehyde appears to be associated with hepatotoxicity depends on the route of exposure could include direct effects on hepatocytes or indirect effects through immune system. There is loss of normal lobular architecture of the liver indicating infiltration of mononuclear inflammatory cells in portal tracts compared to vehicle control [60]. Administration with acute over doses of Aceclofenac (50mg/kg b.wt.) can cause potentially liver damage showing mild necrosis and inflammation within the hepatic parenchyma [61,62]. Treatment with test extracts at both dose levels (200 mg/kg b.wt, 400 mg/kg b.wt) restored the architecture damage due to formaldehyde indicating protective effect against reactive metabolites.

CONCLUSION

Medicinal plants are the Heart of nature and are considered as the back bone of Traditional medicine used in various ailments. From the above considerations it can be concluded that the HAME possess antiarthritic activity, it might be due to the presence of phytochemical constituents such as flavonoids and tannins which restored the altered hematological and biochemical parameters evidenced by radiographical examinations. Moreover, in the above study, histopathology of liver has been performed revealed the effect of Aceclofenac at acute overdoses and formaldehyde causing damage to the architecture of hepatocytes, the test drugs at both dose levels (200mg/kg b.wt. and 400 mg/kg b.wt.) restored architecture of hepatocytes due to formaldehyde induced hepatic damage. Further investigation is required to isolate the active principle responsible for the chondroprotective effect without inducing liver damage.

ACKNOWLEDGEMENTS

Authors are grateful to the management of Seven Hills College of Pharmacy (SHCP), Tirupati, Andhra Pradesh and Dr. M. NiranjanBabu, Principal-SHCP for their encouragement and support to carry out this Research.

REFERENCES

- [1] Raveesha P, Chandrasekhar K B, Natural Remedies A cure for arthritis?, Journal of Comprehensive Pharmacy 2015; 2(4): 115-119.
- [2] Kore KJ, Shete RV, Desai NV. Anti-Arthritic activity of Hydroalcoholic extract of Lawsonia Innermis , International Journal of Drug Development & Research 2011 ; Vol. 3 , Issue 4.
- [3] Vikas K & Firoz A & Amita V & Mohd M. Therapeutic effect of umbelliferon- α -D-glucopyranosyl-(21 \rightarrow 1II) - α -D-glucopyranoside on adjuvant-induced arthritic rats, J Food SciTechnol 2015; 52(6): 3402–3411.
- [4] Jyoti BW, Ramesh LS, Unnati BP. Rheumatoid arthritis and herbal drugs: A review, The Journal of Phytopharmacology 2015; 4(6): 311-318.
- [5] Jaya Sankar Reddy V, DevalRao G, Rajya Lakshmi G. A Review on Anti-Arthritic Activity of Some Medicinal Plants, Journal of Global Trends in Pharmaceutical Sciences 2014; 5(4): 2061-2073
- [6] Nishat F, Syeda Jabeen F. Pharmacological Screening for Anti-arthritic activity of Moringaoleifera , Asian Journal of Pharmaceutical and Clinical Research 2016; Vol 9(3): 106-111.
- [7] Saloni S, Saroj A. Pharmaceutical activities of Phytochemicals in Murraya spp. a review, Journal of Pharmacy Research 2015; 9(4): 217-236.
- [8] Amina K & Mahmudur R & Shamima J. Preliminary phytochemical, cytotoxic, thrombolytic and antioxidant activities of the methanol extract of *Murraya exotica* Linn. Leaves, Orient Pharm ExpMed 2014; 14: 223–229.
- [9] Gill NS, Kaur N, Arora R. An overview on: *Murraya paniculata* Linn., International Journal of Institutional Pharmacy and Life Sciences 2014; 4(4): 1-11.
- [10] Choudhary MI, Azizuddin, Khalid A, Sultani SZ, Atta-ur-Rahman. A new coumarin from *Murraya* paniculata. Planta Med. 2002; 68(1): 81-3.
- [11] Zhang JY, Li N, Che YY, Zhang Y, Liang SX, Zhao MB, et al. Characterization of seventy polymethoxylated flavonoids (PMFs) in the leaves of *Murraya paniculata* by on-line high-performance liquid chromatography coupled to photodiode array detection and electrospray tandem mass spectrometry, J Pharm Biomed Anal. 2011; 56(5): 950-61.
- [12] Sundaram M, Sivakumar, Karthikeyan, Bhuvaneshwar, Aishwarya, Thirumalai, Pennarasi. Studies on in vitro antibacterial, antifungal property and antioxidant potency of *Murraya paniculata*, Pak. J. Nutr. 2011, 10: 925–928.

May-June



- [13] Narkhede MB, Ajmire PV, Wagh A.E. Evaluation of antinociceptive and anti-inflammatory activity of ethanol extract of Murrayapaniculata leaves in experimental rodents. Int. J. Pharm. Pharmaceut. Sci. 2012, 4: 247–251.
- [14] Sharker SM, Shahid IJ, Hasanuzzaman M. Antinociceptive and bioactivity of leaves of Murrayapaniculata(L.) Jack, Rutaceae. Rev Bras Farmacogn. 2009; 19: 746-748.
- [15] Kontogiorgis CA, Hadjipavlou-Litina DJ. Synthesis and biological evaluation of novel coumarin derivatives with a 7-azomethine linkage, Bioorg Med Chemo Lett. 2004; 14: 611-614.
- [16] Nakamura T, Kodama N, Oda M, et al. The structure–activity relationship between oxycoumarin derivatives showing inhibitory effects on iNOS in mouse macrophage RAW264.7 cells. J Nat Med. 2009; 63: 15-20.
- [17] Gautam MK, Gangwar M, Singh A, Rao CV, Goel RK. In-vitro antioxidant properties of Murrayapaniculata (L.) leaves extract. Invent J Ethnopharmacol 2012.
- [18] Sawangjaroen N, Phongpaichit S, Subhadhirasakul S, Visutthi M, Srisuwan N, Thammapalerd N. The anti-amoebic activity of some medicinal plants used by AIDS patients in southern Thailand. Parasitol. Res. 2006, 98: 588–592.
- [19] Saeed S, Shah S, Mehmood R, Malik A. Paniculacin, a new coumarin derivative from *Murraya* paniculata, J Asian Nat Prod Res. 2011; 13: 724-727.
- [20] Gautam MK, Singh A, Rao CV, Goel RK. Toxicological evaluation *of Murraya paniculata*(L.) leaves extract on rodents, Am J PharmToxicol 2012; 7(2): 62-67.
- [21] Fiebig M, Pezzuto JM, Soejarto DD, Kinghorn AD. Koenoline, a further cytotoxic carbazole alkaloid from *Murraya koenigii*, Phytochemistry. 1985; 24: 3041-3043.
- [22] Lily EM .Medicinal Plants of East and Southeast Asia. Cambridge, MA, MIT Press 1980 p. 367.
- [23] Mallikarjuna G, Kambagiriswamy C, Prabhakaran V, NiranjanBabu M. Anti-Arthritic Activity of *Ocimum gratissimum* L. on Complete Freund's Adjuvant Induced Arthritic Rat Model, Journal of International Pharmaceutical Sciences 2016; 3(1): 25-35.
- [24] Sarahi M, Miriam N, Maikel V, Nilda M, Rosa M. Effects of D-002 on Formaldehyde-Induced Osteoarthritis in Rats, IOSR Journal Of Pharmacy 2013; 3(7): 09-12.
- [25] Chesbrough M. McArthur J. Laboratory Manual of Rural Tropical Hospitals, The English Language Book Society and Churchill Livingstone: London; 1972.
- [26] Ramnik S. Text book of medical laboratory technology, Jaypee publications, 2006, Pg. 200-693.
- [27] Dheeba B. Therapeutic Efficacy of Spirulina in the Treatment of Formaldehyde Induced Rheumatoid Arthritis in Swiss Albino Mice, Biosciences Biotechnology Research Asia 2012, Vol : 9(1): 321-326.
- [28] Firestein GS. Etiology and pathogenesis of rheumatoid arthritis, In: Harris ED, Budd RC, Genovese MC, Firestein GS, Sargent JS, and Sledge CB. Kelley's Textbook of Rheumatology, Saunders Elsevier, Philadelphia, Pa, USA, 2005, 7, Pg. 996–1042.
- [29] Lemke TL, Williams DA, Foye's principles of medicinal chemistry, 6th edition Lippincott Williams & Wilkins, Philadelphia, 2008, Pg. 954-962.
- [30] Longhuo Wu, Pei Li, Xiao W, Zhenjing Z, Farzin F, and Ruian Xu. Evaluation of anti-inflammatory and antinociceptive activities of Murraya exotica, Pharmaceutical Biology 2010; 48(12): 1344–1353.
- [31] Gautam M K , Singh A, Rao C V and Goel R K. Toxicological Evaluation of Murraya Paniculata (L.) Leaves Extract on Rodents, American Journal of Pharmacology and Toxicology 2012; 7 (2): 62-67.
- [32] Burke MD, Thompson S, Weaver RJ, Wolf CR, Mayer RT. Cytochrome P450 specificities in alkoxyresorufin o-dealkylation in human and rat liver, BiochemPharmacol 1994; 48(5), 923-936.
- [33] Bendele M. Animal models of rheumatoid arthritis, J Musculoskel Neuron Interact 2001; 1: 377-385.
- [34] Greenwald RA. Animal models for evaluation of arthritic drugs, Method Find Clin Pharmacol 1991; 13: 75-83.
- [35] Singh, Majumdar DK. Effects of fixed oil of Ocimum sanctum against experimentally induced arthritis and joint edema in laboratory animals, Pharmaceutical Biology 1996; 34: 218-222.
- [36] Okoli CO, Akah PA, Onuoha NJ, Okoye TC, Nwoye AC, Nworu Ch S, *Acanthus montanus*: An experimental evaluation of the antimicrobial anti-inflammatory and immunological properties of a traditional remedy for furuncles, BMC Complement Altern Med 2008; 8, 27.
- [37] Fatima N, Fatima SJ. Pharmacological Screening for Anti-arthritic activity of *Moringa oleifera*, Asian Journal of Pharmaceutical and Clinical Research 2016; 9(3): 106-111.
- [38] Vishal B, Chandrashekhar M sultanpur. Evaluation of Anti-Arthritis Activity of Asystasia Dalzelliana Leaves, International Journal of Pharmaceutical & Biological Archives 2012; 3(2): 377-382.
- [39] Buadonpri W. Synthetic Curcumin inhibits Carragenan induced Paw edema in rats, J Health Res 2009; 23(1): 11-16.



- [40] Aceto WH, Cowan A. Neurogenic and tissue-mediated components of formalin-induced edema: Evidence for supraspinal regulation. Agents Actions, 1991, 34: 264-269.
- [41] Eric GB, Lawrence JL. Rheumatoid arthritis and its therapy, the textbook of therapeutics drug and disease management, Baltimore: Williams and Wilkins company, 1996, Pg. 579–595.
- [42] Seyda AKKUS ARSLAN, Figen TIRNAKSIZ. A Non-steroidal Anti –inflammatory Drug: Aceclofenac, FABAD Jornal of Pharmaceutical Sciences 2010; 35: 105-118.
- [43] Rupali K, Mulik RSA, Badgujar L, Paradkar AR, Mahadik KR, Bodhankar SL, Sharma S. Development and Characterization of Microemulsion Formulations for Transdermal Delivery of Aceclofenac : A Research, International Journal of Drug Formulation and Research 2010; 1(1): 359-386.
- [44] Rajesh S, Pallavi B, Pramjit A. Sub-Chronic Toxicological Evaluation of Aceclofenac in Rats, Pharma Science Monitor- An International of Pharmaceutical Sciences 2011; 2(3): 62-72.
- [45] Yend SR, Sannapuri VD, Vyawahare NS, Harle UN. Antirheumatoid activity of aqueous extract of *Piper nigrum* on Freund's Adjuvant induced arthritis in rats, Int J PharmaSci Res 2010; 1(1): 129-33.
- [46] Mowat G. Haematological abnormalities in rheumatoid arthritis, semin arthritis rheum 1971; 1, 195.
- [47] Franch A, Castellote C, Castell M. Blood lymphocyte subsets in rats with adjuvant arthritis, Annals Rheum. Dis. 1994; 53: 461-466.
- [48] Ekambaram S, Perumal SS, Subramaniam V. Evaluation of antiarthritic activity of *Strychnospotatorum* Linn seeds in Freund's adjuvant induced arthritic rat model, BMC Complementary and Alternative med 2010; 1-9.
- [49] Greenwald RA. Animal models for evaluation of arthritic drugs. Methods of Clinical Pharmacology, 2001, 45, 27-30.
- [50] Steegle R, Huggins AK, smith MJH., Bio chem., Pharmacol 1961; 7: 151.
- [51] Selvarani K , Viji Stella Bai G. Anti- Arthritic Activity of Cayratiapedata leaf extract in Freund's adjuvant induced arthritic rats, International Journal of Research in Plant Science 2014; 4(2): 55-59.
- [52] Sodicoff CH. Laboratory Profiles of Small Animal Diseases, A Guide to Laboratory Diagnosis: 2nd edn., Mosby- Year Book, Inc., St Louis, 1995, pp: 3-20.
- [53] Jacques D, Cauzinille L, Bouvy B, Dupre G. A retrospective study of 40 dogs with polyarthritis. Vet. 2002, 31: 428-434.
- [54] Telang RS. Studies on analgesic and anti inflammatory activities of *Vitex negundo*, Indian Journal of Pharmacology 1999; 31(5): 363-366.
- [55] Chandra S, Chatterjee P, Dey P, Bhattacharya S. Evaluation of in vitro anti-inflammatory activity of coffee against the denaturation of protein, Asian Pac J Trop Biomed. 2012; 2: S178–S180.
- [56] Grant NH, Alburn HE, Kryzanauskas C. Stabilization of serum albumin by anti-inflammatory drugs, Biochem Pharmacol. 1970; 19:715–722.
- [57] Daniel LS, Deborah H. Radiographic Assessment of Osteoarthritis, AmFam Physician 2001, 64: 279-287.
- [58] Akimoto H, Yamazaki R, Hashimoto S, Sato T, Ito A. 4'-Hydroxy Aceclofenac suppresses the interleukin-1-induced production of promatrix metalloproteinases and release of sulfated-glycosaminoglycans from rabbit articular chondrocytes, Eur J Pharm 2000; 401:429-436.
- [59] Yamazaki R, Kawai S, Mizushima Y, Matsuzaki T, Hashimoto S, Yokokura T, Ito A. A major metabolite of Aceclofenac, 4'-Hydroxy Aceclofenac suppresses the production of interstitial pro-collagenase/ proMMP-1 and pro-stromelysin-1/proMMP-3 by human rheumatoid synovial cells, Inflamm Res 2000; 49:133-138.
- [60] Beall JR, Ulsamer AG. Formaldehyde and hepatotoxicity: a review, J Toxicol Environ Health 1984; 14(1): 1-21.
- [61] Zaragoza MA, Alfonso MV, Roig CE. NSAID induced hepatotoxicity : Aceclofenac and diclofenac, Rev Esp Enferm Dig 1995; 87(6): 472-475.
- [62] Prieto de Paula JM, Romero CR, Villamandos NYV. Hepatic toxicity caused by Aceclofenac, Gastroenterologia Hepatologia 1997; 20 (3): 165.